Normal cut-  
section of  
artery



Tear in \_\_\_\_\_  
artery wall



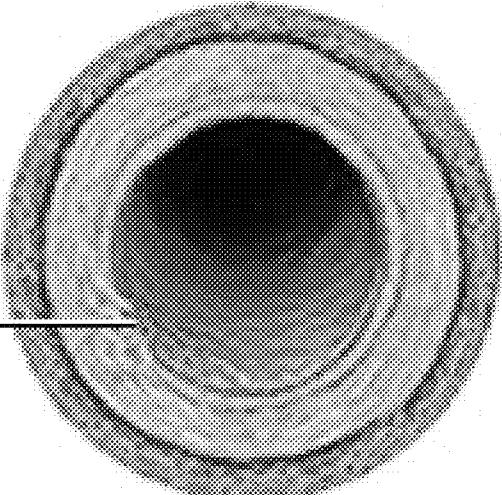

Fatty material  
is deposited \_\_\_\_\_  
in vessel wall



Narrowed  
artery \_\_\_\_\_  
becomes  
blocked by  
a blood clot



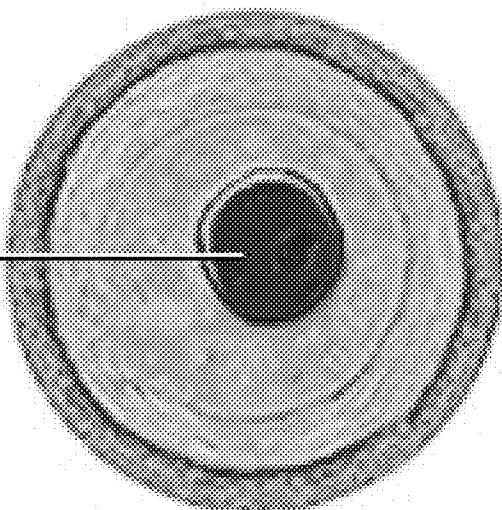

©ADAM